# Neuronal Physiology following Proton Radiation Exposure

Andre Obenaus, Ph.D.

Director, Non-Invasive Imaging Laboratory,  
Radiobiology Program, Radiation Medicine Department  
Loma Linda University

# Neuronal Changes following Radiation



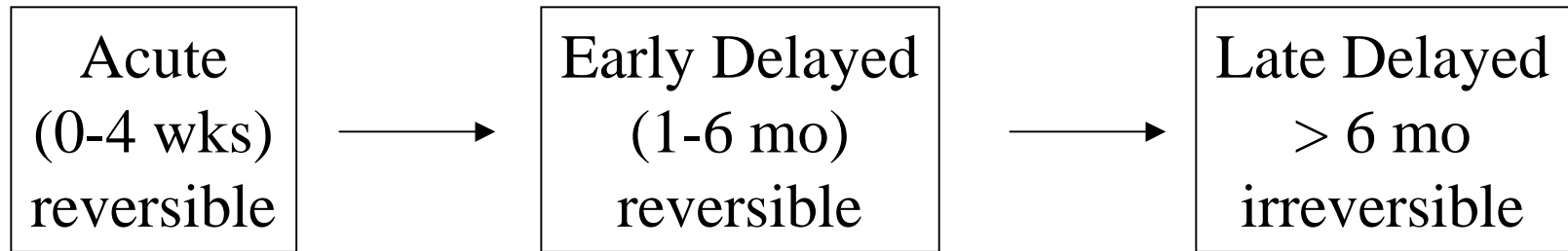

# Consequences



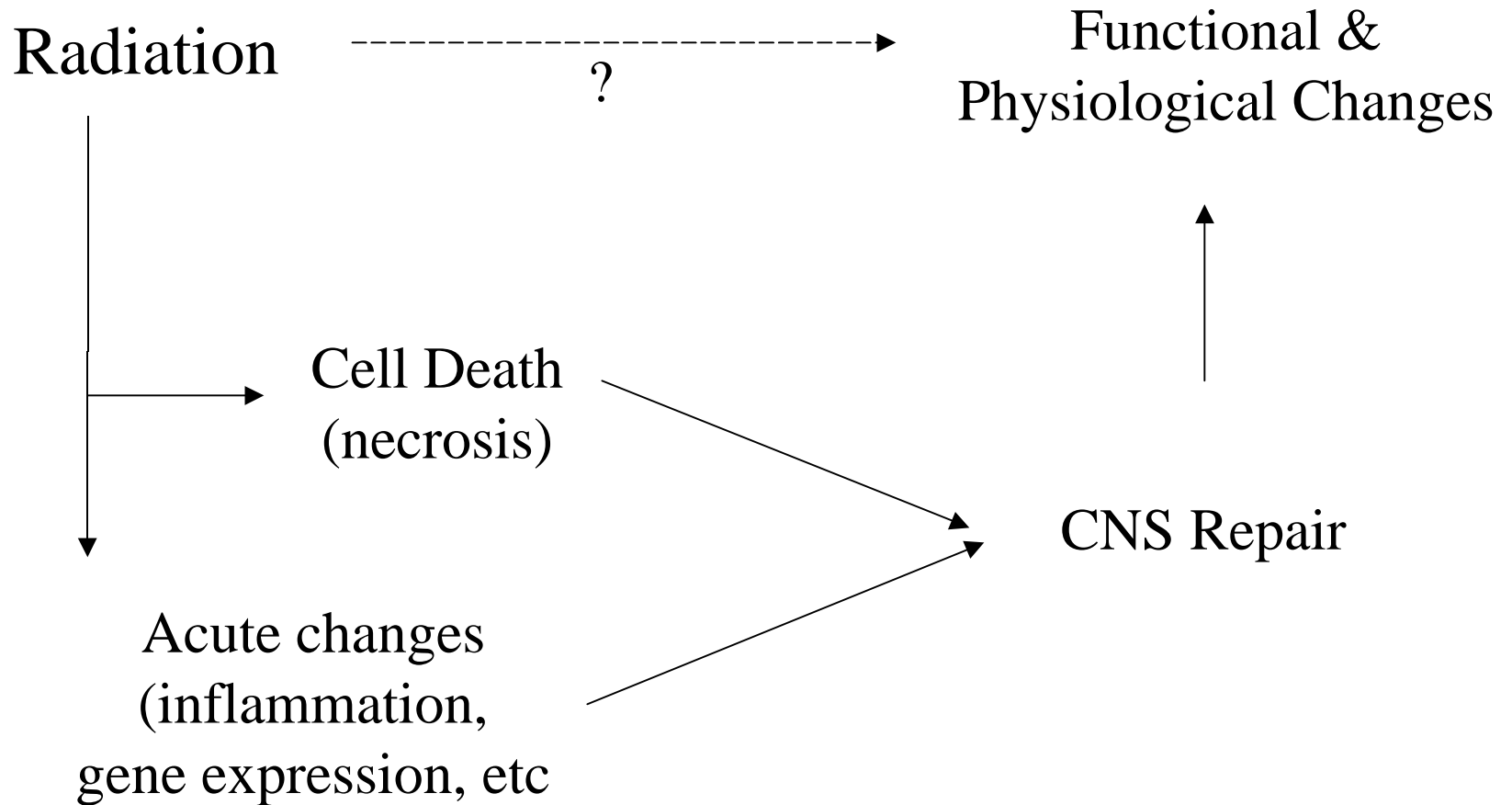

# Critical Questions?

- What are the CNS effects of proton radiation ( $>10$  MeV)?
- How do non-neuronal cells (glial etc) interact with neuronal cells after exposure?
- Is CNS connectivity altered after radiation?
- Are there potential biomarkers or other identifiers for CNS injury after radiation?

# CNS Effects of Proton Radiation?

- What are the functional consequences of radiation to neuronal populations?
- Single large dose: Bad?  
Multiple small doses: Worse?  
Time dependence of exposure?
- Critical sites within the brain that may be susceptible to radiation-induced damage?
- Are neuronal precursor cells especially vulnerable to radiation? Functional implications?

# Neuronal vs. Non-neuronal?

- Differential sensitivity between neurons vs. non-neuronal cells?
- Which non-neuronal cells are most important? Microglia, astrocytes, etc.
- Speed and magnitude of response? Dose dependence? Dependent on number of neurons present?

# Altered CNS connectivity?

- Are white matter tracts more important than gray matter regions?
- Neuronal reorganization? Large scale cortical remodeling vs. small regional changes?
- Functional consequences of altered connectivity?

# CNS Biomarkers?

- Invasive vs. non-invasive techniques?
- Highly sensitive biomarker? With dose dependence?
  - Brain metabolites?
  - Oxygen status / consumption?
  - Metabolic needs?
- Relatively rapid, simple assay?



# Potential Techniques

- Electrophysiology
  - Functional assessment of circuitry
  - Tests small group of cells
- Magnetic resonance imaging
  - Rapidly survey large brain regions
  - Anatomical, metabolic, functional imaging
  - Complimentary histology

# In Vivo & In Vitro Electrophysiology

- Advantages
  - Single cell or small populations (<500 cells)
  - In vitro studies examine short time periods (<24 hours) ie: acute effects
  - In vivo studies examine long time periods (>24 hours) ie: chronic changes
  - Can examine channels, synaptic and network changes

# In Vivo & In Vitro Electrophysiology

- Disadvantages
  - Examines only regional changes
  - Time consuming to perform, but excellent data
  - Requires specialized equipment (~\$150K) and trained personnel
  - Need to determine which test to run

## Changes in paired pulse inhibition after PPS

Short ISI (40 ms)

Long ISI (700 ms)

Frequency- dependent (2 Hz)

Before PPS



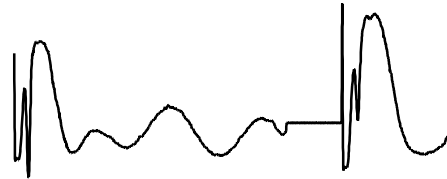

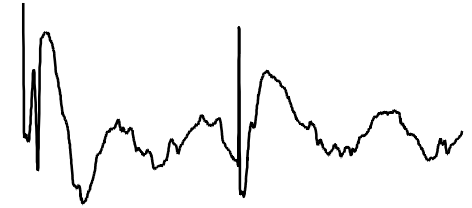

1 week  
after PPS

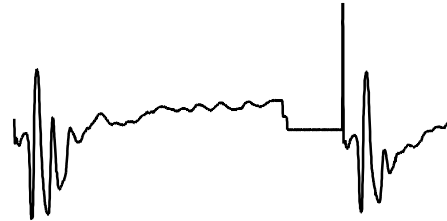

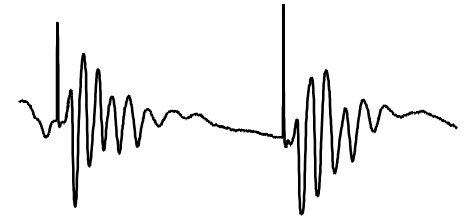

4 weeks  
after PPS

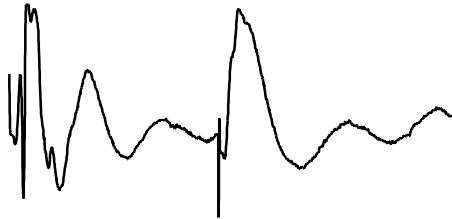

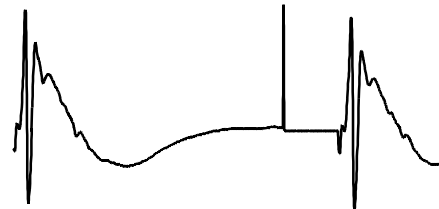

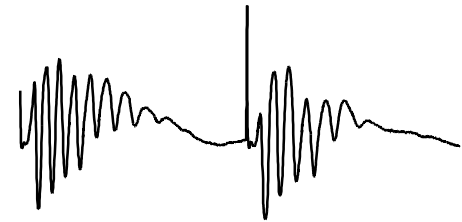

1 mV

# Synaptic Reorganization



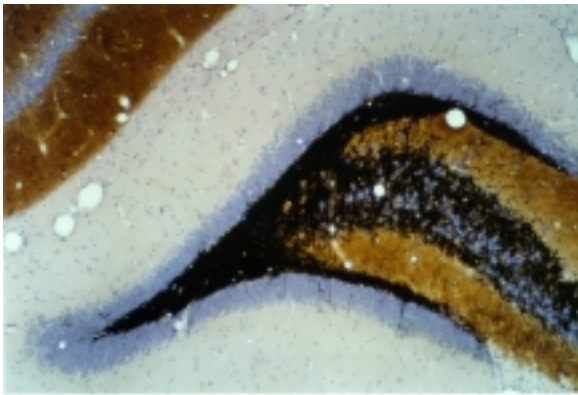

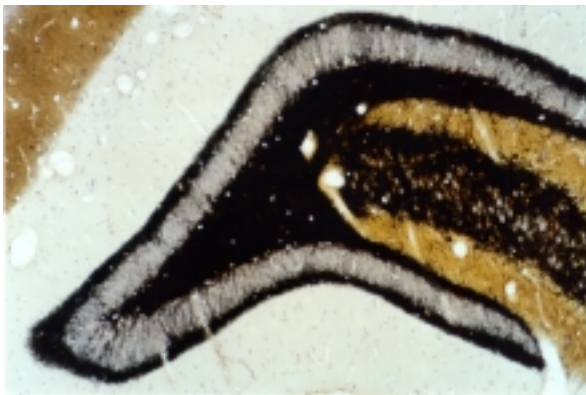

A No Sprouting



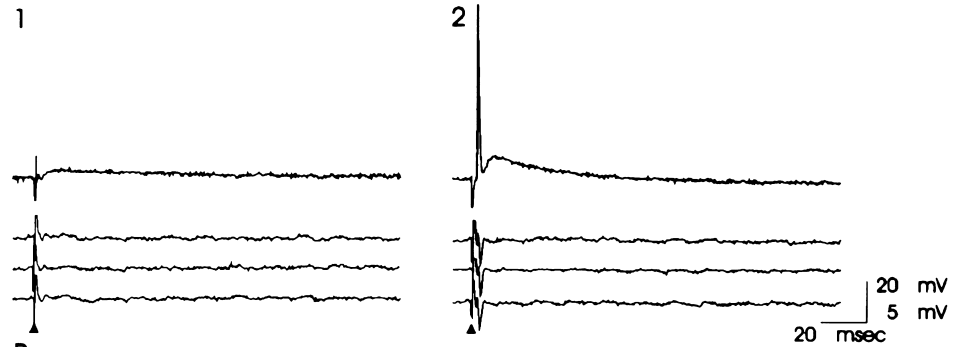

B Sprouting



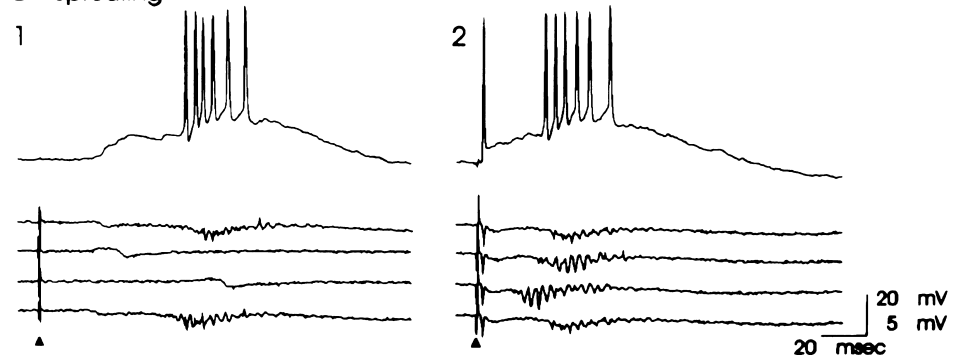

# Advantages of MRI

- “natural” reporter – protons from H<sub>2</sub>O
- non-invasive
- multiple contrast levels
- physiologically relevant time

# Disadvantages of MRI

- insensitive -  $10^{17}$  spins req'd
- skilled research/ technical personnel required
- expensive
  - 1-2 M\$ to buy
  - 130K\$/y to maintain

# MRI Modalities

- T1 - anatomical, relaxation times
- T2 - anatomical, relaxation times
- Spectroscopy - metabolite levels
- Diffusion-Weighted - mobility of protons
- Perfusion-Weighted - blood flow
- Blood Oxygenation Level Dependent (BOLD) MRI - activity-related brain function



# MRI Methods



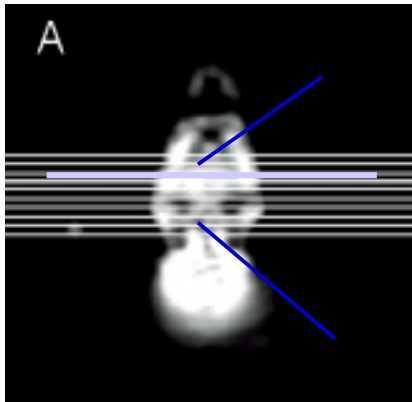

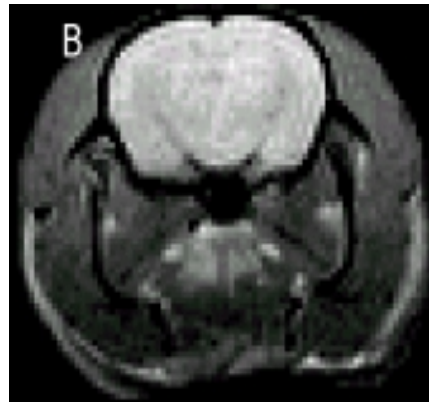

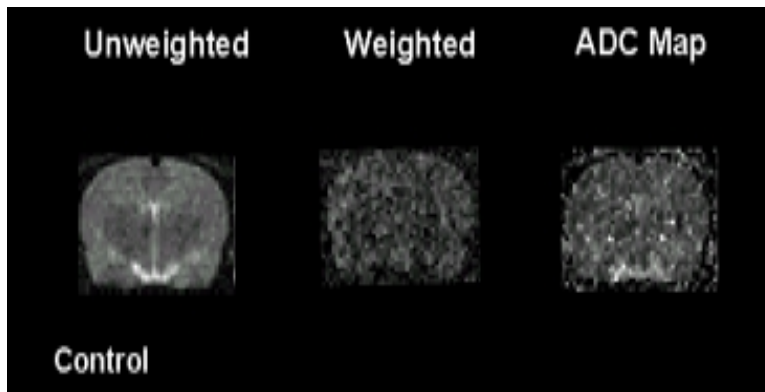

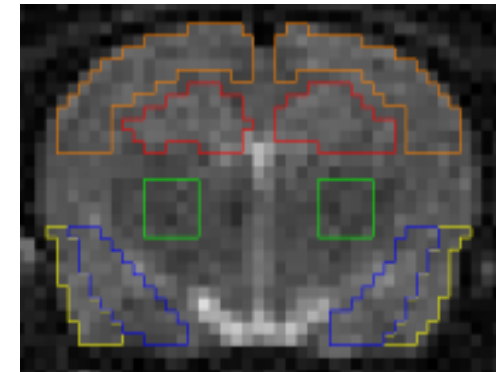

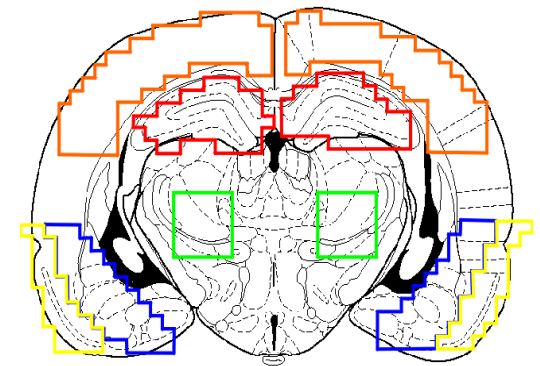

Unweighted

Weighted

ADC Map



Control



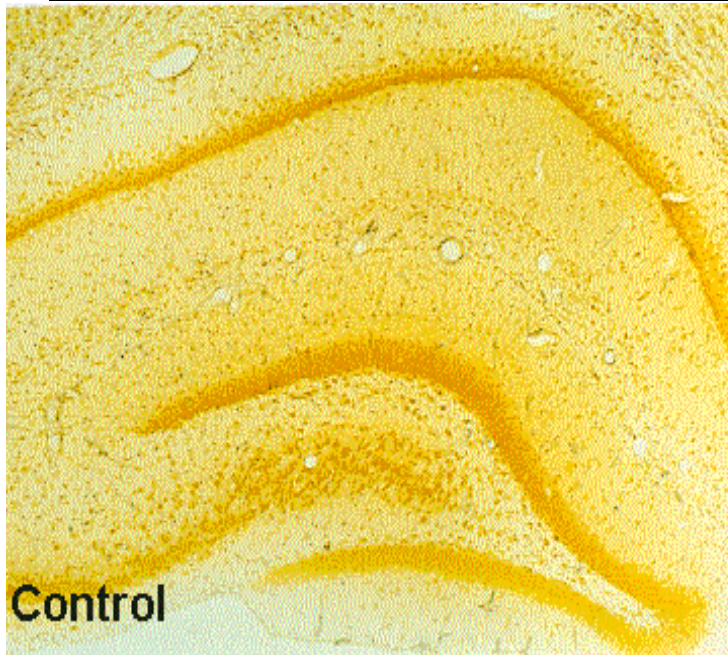

Control

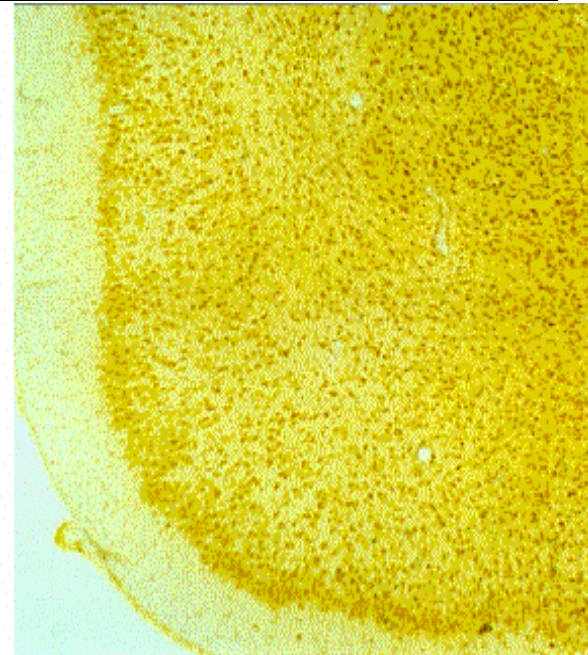

Unweighted

Weighted

ADC Map



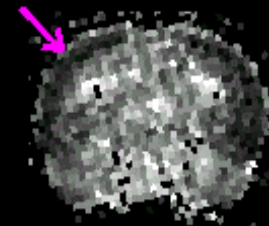

12 Hr



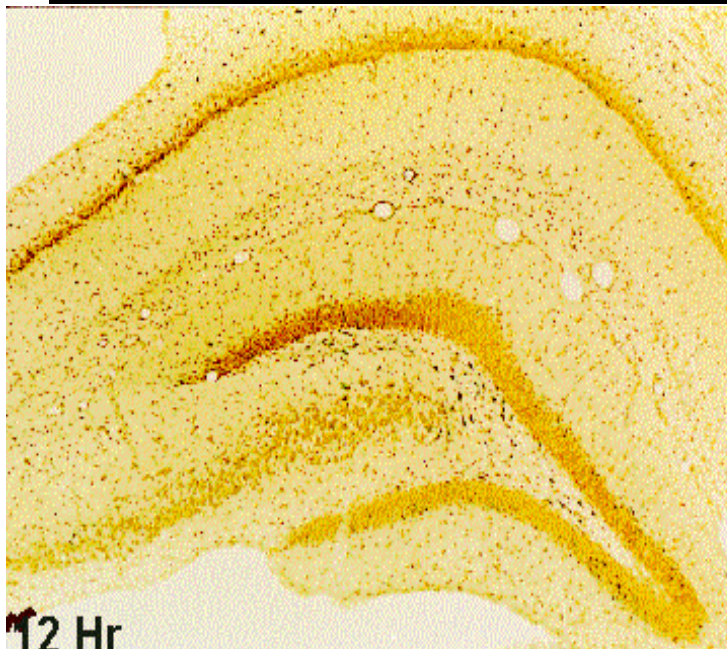

12 Hr



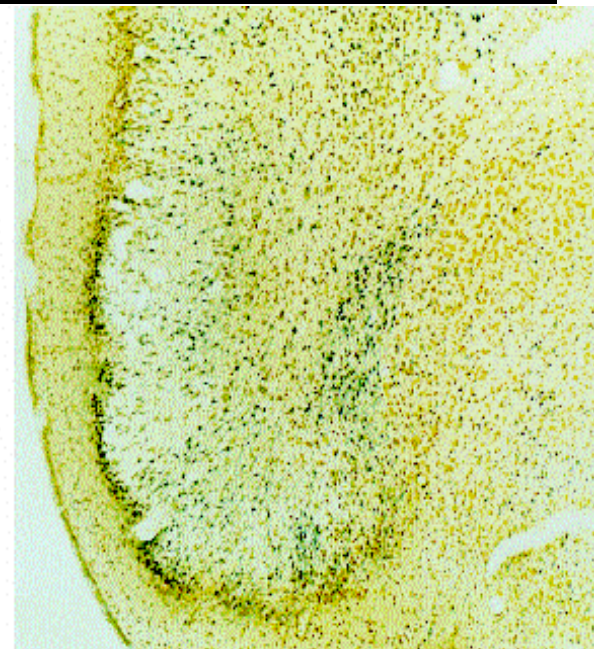

# DWI Tract Tracing

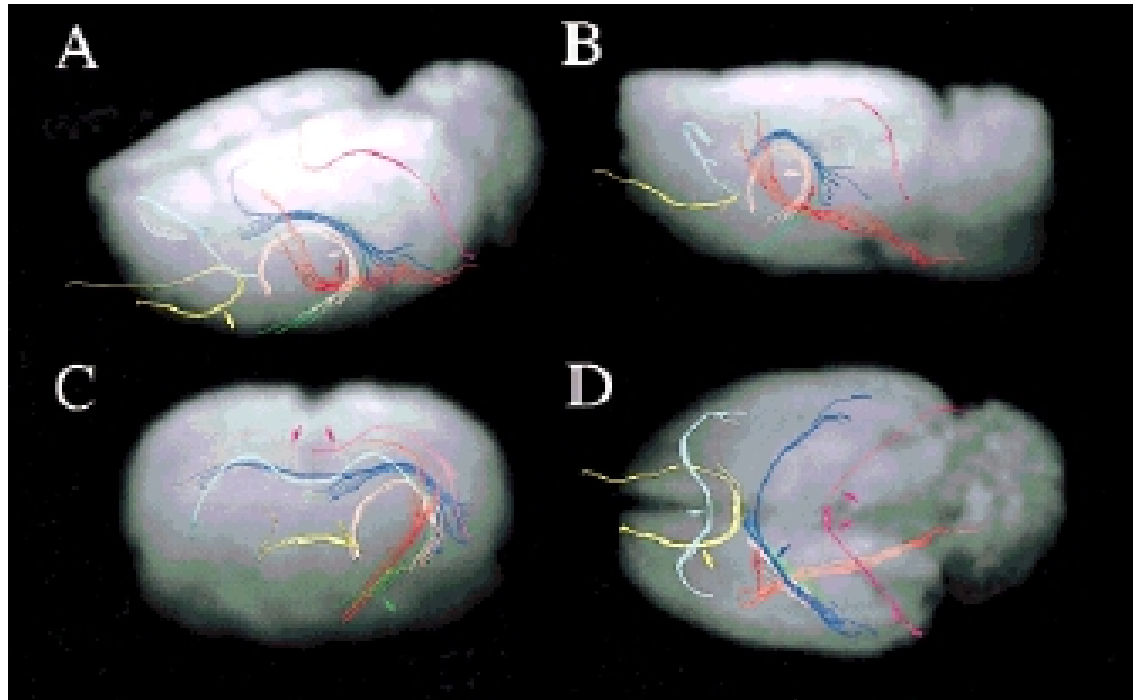

In vivo 3D-fiber reconstruction for the rat brain.

Light blue: genu of corpus callosum, pink: splenium of corpus callosum, blue: fimbria, red: internal capsule, green: optic tract, peach: stria terminalis, yellow: anterior commissure.

# Tumor MRI/MRS

## MRI

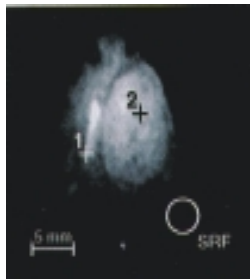

Flash Image

Histology

## MRS Maps



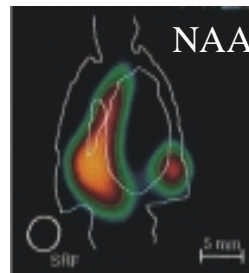

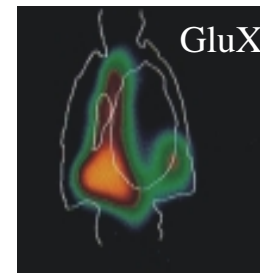

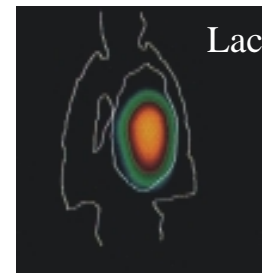

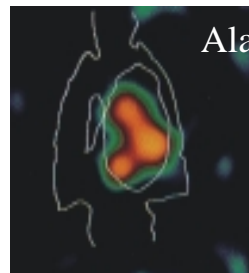

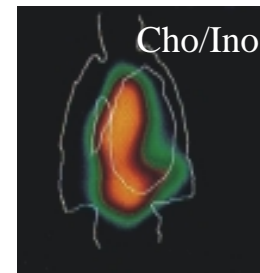

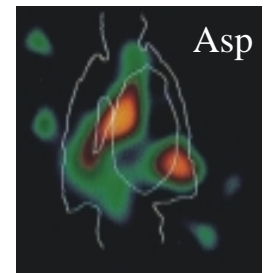

# Proton Irradiation



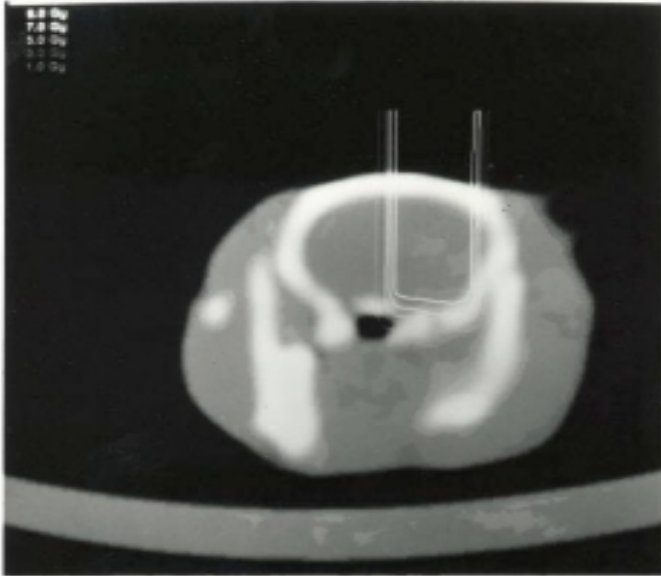

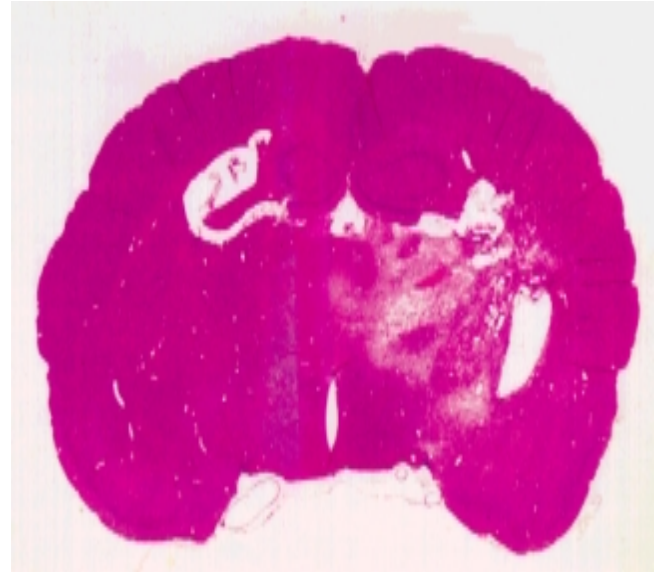

# Summary

- Obtainable short-term goals (<5 yrs):
  - Better understanding of radiation effects on CNS:
    - cellular, and
    - functional & physiological consequences
  - Sensitivity profiles of various brain regions
  - Understanding of neuronal and non-neuronal interactions?
  - Development of potential “biomarker”

# Summary

- Long-term goals (>5 yrs):
  - Significance of dose(s) on CNS function
  - Long-term changes associated with radiation
    - Connectivity
    - Behavior
    - Cognition
  - Precise biomarkers with high specificity and sensitivity
  - Neurological immune responsiveness